

Pre-Invasive Ovarian Mucinous Tumors Are Characterized by *CDKN2A* and *RAS* Pathway Aberrations

Sally M. Hunter¹, Kylie L. Goringe^{1,2}, Michael Christie^{3,4}, Simone M. Rowley¹, David D. Bowtell^{1,2}, on behalf of the Australian Ovarian Cancer Study Group^{1,5}, and Ian G. Campbell^{1,2}

Abstract

Introduction: Mucinous tumors are the second most common form of epithelial ovarian tumor, yet the cell of origin for this histologic subtype remains undetermined. Although these tumors are thought to arise through a stepwise progression from benign cystadenoma to borderline tumor to invasive carcinoma, few studies have attempted to comprehensively characterize the genetic changes specific to this subtype or its precursors.

Methods: To explore the spectrum of genomic alterations common to mucinous tumors we carried out high-resolution genome-wide copy number analysis, mutation screening by Sanger sequencing and immunohistochemistry on a series of primary ovarian mucinous cystadenomas ($n = 20$) and borderline tumors ($n = 22$).

Results: Integration of copy number data, targeted mutation screening of RAS/RAF pathway members and immunohistochemistry reveals that p16 loss and RAS/RAF pathway alterations are highly recurrent events that occur early during mucinous tumor development. The frequency of concurrence of these events was observed in 40% of benign cystadenomas and 68% of borderline tumors.

Conclusions: This study is the largest and highest resolution analysis of mucinous benign and borderline tumors carried out to date and provides strong support for these lesions being precursors of primary ovarian mucinous adenocarcinoma. The high level of uniformity in the molecular events underlying the pathogenesis of mucinous ovarian tumors provides an opportunity for treatments targeting specific mutations and pathways. *Clin Cancer Res*; 18(19); 1–11. ©2012 AACR.

Introduction

Despite significant progress in recent years in identifying and defining the molecular pathogenesis of precursor lesions for individual histologic types of epithelial ovarian carcinoma (EOC), 1 question remains to be definitively answered: is there such a thing as a primary EOC? Endometrioid and clear cell ovarian carcinomas have been shown to arise from the endometrium via endometriosis (1–4). Growing evidence suggests high grade serous carcinomas (HGSC) arise from precursors in the fallopian tube, particularly the fimbriae (5–8), and more recently endo-

metrial intraepithelial carcinoma has also been proposed as a precursor lesion to HGSC (9). Preliminary work has suggested that the epithelium of ovarian epithelial inclusions and ovarian borderline serous tumors, which are the presumed precursors to low grade ovarian serous carcinomas, may transit from the fallopian tube and undergo neoplastic changes once in the ovarian milieu (10–12).

Mucinous ovarian carcinomas (MOC) have historically generated the greatest doubt over their site of origin, with some suggestions that there may be no such thing as a primary MOC and that all carcinomas of this type represent metastases to the ovary from extra-ovarian sites such as the colon or pancreas. Risk factors associated with MOCs are distinct from those recognized for the serous and endometrioid subtypes (13–15), further suggestive of a unique aetiology. The cell of origin for primary ovarian mucinous tumors remains unknown. Co-occurrence of mucinous ovarian tumors (MOT) with Brenner (transitional cell) components is thought to suggest a common origin and has implicated para-ovarian transitional cells as potential cells of origin (16), however, the evidence remains circumstantial. More recent reports of mucinous metaplasia of fallopian tube epithelium in the presence of chronic inflammation and without evidence of co-occurring malignancy has provided an alternative and compelling potential origin for MOTs (17).

Authors' Affiliation: ¹Centre for Cancer Genomics and Predictive Medicine, Peter MacCallum Cancer Centre, East Melbourne; ²The Department of Pathology, University of Melbourne, Parkville; ³Ludwig Institute of Cancer Research, Royal Parade; ⁴Department of Anatomical Pathology, Royal Melbourne Hospital, Parkville, Australia; and ⁵The full Australian Ovarian Cancer Study Group can be found at www.aocstudy.org

Note: Supplementary data for this article are available at Clinical Cancer Research Online (<http://clincancerres.aacrjournals.org/>).

Corresponding Author: Ian Campbell, VBCRC Cancer Genetics Research Laboratory, Peter MacCallum Cancer Centre, Locked Bag 1, A'Beckett Street, Melbourne, VIC 8006, Australia. Phone: 613-9656-1803; Fax: 613-9656-1411; E-mail: Ian.Campbell@petermac.org

doi: 10.1158/1078-0432.CCR-12-1103

©2012 American Association for Cancer Research.

Translational Relevance

Current treatments for epithelial ovarian cancers are uniform across all histologies of epithelial ovarian carcinomas despite the known molecular differences between histologic groups. Mucinous ovarian carcinomas (MOC) have been consistently reported to have lower platinum sensitivity and poorer response rates relative to other histologic types. Molecular characterization of mucinous ovarian tumors (MOT) has been limited. This study carried out high-resolution molecular characterization of putative precursors to primary MOCs, namely mucinous cystadenomas and borderline tumors, as a means of providing a deeper understanding of the origins and key genetic events in initiation and progression of mucinous ovarian neoplasms. These data may offer opportunities for improvement of treatment options, particularly if it can be shown that MOTs share molecular signatures with mucinous cancers from other organs.

Mucinous tumors are the second most common form of epithelial ovarian tumor, accounting for 36% of all epithelial ovarian tumors, 81% of which are benign cystadenomas, 14% borderline (atypical proliferative), and 5% malignant (18). Current treatments for epithelial ovarian cancers are typical across all histologies of EOC despite the known differences in characteristic molecular events between histologic groups. MOCs have been consistently reported to have lower platinum sensitivity and poorer response rates relative to other histologic types (19–22). Thorough molecular characterization of mucinous ovarian cancers may provide opportunities for improvement of treatment options particularly if it can be shown that MOC share molecular signatures with mucinous cancers from other organs, consistent with the overlapping histologic and clinicopathological features of mucinous cystic tumors of the ovary, pancreas, liver and retroperitoneum (23–26).

Previous studies have identified *KRAS* mutations as a common defect across ovarian mucinous cystadenomas, borderline tumors and carcinomas. In contrast to serous cystadenomas and cystadenofibromas in which such mutations are not observed (27–29), the rate of *KRAS* mutation in mucinous cystadenomas has been reported at 46% to 55% (30–32). This rate increases to 63% to 73% in borderline tumors (31, 33) and 75% to 85% in mucinous carcinomas (31, 33). This molecular evidence, combined with the presence of benign and borderline epithelium in 70% to 90% of MOCs (34–36), has provided some basis for a linear progression model for these tumors. Identification and characterization of precursor lesions can be highly informative, allowing the determination of initiating molecular events and establishing a benchmark for molecular progression models, with the potential to identify biomarkers for invasive potential. This study aimed to carry out high-resolution molecular characterization of

putative precursor lesions to primary MOCs, namely mucinous cystadenomas and borderline tumors, using genome-wide copy number analysis, mutation screening and immunohistochemistry.

Materials and Methods

Tissue samples

Fresh frozen tissue samples were used for copy number and mutation analyses. All samples were collected with the patient's informed consent and the study was approved by the Human Research Ethics Committees at the Peter MacCallum Cancer Centre. Patients with ovarian tumors were identified through 2 primary sources: (a) hospitals in the Wessex Region, UK ($n = 18$; ref. 37); (b) the Australian Ovarian Cancer Study (AOCS; $n = 24$; ref. 38). The AOCS (www.aocstudy.org) was approved by the Human Research Ethics Committees at the Peter MacCallum Cancer Centre, Queensland Institute of Medical Research, University of Melbourne and all participating hospitals. Pathology review was done independently by an anatomical pathologist (MC) for this study, and assessed the histology and likelihood of primary ovarian status (39). Pathology review was conducted on cryosections adjacent to the tissue from which DNA was extracted. Formalin-fixed paraffin embedded samples for tissue microarray (TMA) analyses were obtained through AOCS.

Microdissection and DNA extraction

A representative hematoxylin and eosin stained section was assessed and needle microdissection was done on subsequent 10- μ m sections to obtain high percentage tumor epithelial cell and fibroblast cell components. DNA was extracted using the Qiagen Blood and Tissue Kit (Qiagen). Normal DNA extracted from blood lymphocytes was available for 38 patients, where this was not available matched DNA from stroma with confirmed normal copy number was used.

Copy number arrays

The Affymetrix SNP6.0 Human Mapping (1.8 M probe set) array was used for ultrahigh resolution allele-specific copy number analysis, although before its release the Affymetrix 500K array was used (samples 446, 214, and 289 only). Arrays were carried out as recommended by the manufacturer with the exception that the input was reduced from the recommended 500 to 250 ng by reducing reaction volumes by half for all processes before the SNP6.0 PCR step. Reduction in DNA input does not result in any loss in the quality of the data. MAPD scores of ≤ 0.4 were achieved for all samples run on the SNP6.0 platforms. All SNP data has been made publicly available through Gene Expression Omnibus GSE39076 (<http://www.ncbi.nlm.nih.gov/geo/>).

SNP array data were analyzed using Partek Genomics Suite 6.5, using paired and unpaired copy number generation, allele-specific copy number analysis and circular binary segmentation to identify regions of somatic copy number aberration and LOH (Supplementary Tables S4 and S5). The threshold for gains was 2.3 copies and losses 1.7

copies. Homozygous deletions (HD) were less than 0.75 copies. Regions of LOH were less than 0.5 copies of the minimum allele. Regions of CN aberration and LOH were confirmed through examination of allele-specific copy number ratios. Nexus Copy Number 6.1 Discovery Edition (BioDiscovery, Inc.) was also used for paired copy number analysis. Quadratic correction was used to smooth noise in the data, probes were recentred around the median copy number, and segmentation was based on a minimum of 3 probes/segment. Default settings were used for calling copy number variation: high gain (0.7), gain (0.1), loss (-0.15), and big loss (-1.1).

Mutation screening

Whole genome amplified (WGA) DNA was used for mutation screening, with 50 ng of DNA amplified using the REPLI-g Mini kit (Qiagen). DNA sequencing was done by Sanger sequencing using BDT v3.1 reagents (Applied Biosystems) and an ABI3130 sequencer. Sequencing was used to identify the most common ovarian tumor mutations: all samples were assessed at *BRAF* codon 600, *KRAS* codons 12, 13, *TP53* exons 4 to 9 and *CDKN2A* exons 1 to 3, and a subset were also tested for *KRAS* codon 61, *NRAS* codons 12, 13, and 61, *HRAS* codons 12, 13, and 61 ($n = 13$), and *ERBB2* exon 20 ($n = 23$). Primer sequences are detailed in Supplementary Table S1.

Immunohistochemistry

TMAAs were constructed by AOCS from formalin-fixed, paraffin embedded tissues from representative 1 mm cores. Three-micrometer sections of the TMA were stained using antibodies for p16 (clone E6H4, Cintec - 9511), p53 (clone DO-7, Novocastra - NCL-p53-DO7), CK7 (clone OV-TL 12/30, Dako - M7018), CK20 (clone Ks20.8, Novocastra - NCL-CK20), and p-ERK (Cell Signaling, Cat #4370, 1/200). P-ERK staining was carried out using a DAKO Autostainer, whereas the remainder were run on a Ventana Benchmark Ultra Immunostainer using Ventana Ultraview detection reagents.

Scoring was done using a semiquantitative method, based on staining intensity (none = 0, weak = 1, moderate = 2, strong = 3) and percentage of cells stained (0 = 0%, 1 = <1%, 2 = 1% to 10%, 3 = 10% to 33%, 4 = 33% to 66%, 5 = >60%). These scores were added for a final score of 0 to 8 for all stains. Cytokeratins 7 and 20 were exclusively cytoplasmic stains with any staining considered positive. CK7 staining was highly homogeneous, strong and diffuse in almost all cases. CK20 staining was typically consistent between cores within a sample, but varied significantly within the cohort, with negative, strong diffuse and strong focal staining observed. p53 staining was exclusively nuclear and was considered positive when >10% of cells stained moderately strongly (overall score >5 to 6). P-ERK staining was observed to be both nuclear and/or cytoplasmic and typically displayed significant staining heterogeneity within and between tumor cores. p16 staining was predominantly cytoplasmic with some nuclear staining, and also displayed some staining heterogeneity. P-ERK and p16 were consid-

ered to positive staining if >10% of cells stained moderately-strongly (overall score >5 to 6). Representative staining images can be found in the Supplementary data (Supplementary Figure S1).

Results

Copy number and loss of heterozygosity analysis identify recurrent targeting of *CDKN2A/2B*

To identify recurrent genomic alterations in pre-invasive MOTs, high-resolution copy number data was generated for the epithelium and stroma from 20 benign and 22 borderline mucinous tumors using Affymetrix SNP6.0 and 500K arrays. The majority of both benign and borderline mucinous tumors had detectable genomic copy number aberrations (CNAs; 14/20 benign, 18/22 borderline). The most highly recurrent feature across both benign and borderline tumors was loss of heterozygosity (LOH) targeting chromosome 9 and 9p and focal hemizygous and HDs targeting 9p21.3 (Tables 1 and 2, Fig. 1). The minimal region of loss among samples harboring 9p deletions encompassed both the *CDKN2A* and *CDKN2B* genes (Fig. 2). LOH (hemizygous deletion or copy neutral LOH) of 9p was detected in 60% of the benign tumors and in 77% of the borderline tumors. The frequency of HDs targeting *CDKN2A/2B* was significantly higher in borderline tumors compared with benign tumors 55% versus 20%; Fisher's exact test $P = 0.03$. In our previous study of invasive MOC (40), we observed 9p LOH in 10 of 12 cases (83%), and HD in 6 of 12 cases (50%).

CNA and LOH events elsewhere in the genome were less common. Gain of chromosome 7 or 7p and LOH of chromosome 21 were observed in 4 of 22 (18.2%) and 2 of 22 (9.1%) of the borderline tumors, respectively. These CNAs were not detected in benign tumors (Table 1) but have been previously observed in invasive mucinous tumors (refs. 41, 42; Fig. 1). Other recurrent aberrations observed in benign, borderline and invasive MOTs included gain of 1q and 17q, and LOH of 17p, however, only 17p LOH was present in more than 30% of samples (in invasive cases). No CNA or LOH events were present at significantly different frequencies between benign, borderline and invasive MOT, although the power to detect such differences was limited by the small number of invasive cases available.

Stromal copy number aberrations

Stromal copy number aberrations suggestive of synchronous stromal neoplasia were identified in 3 cases (1 benign, 2 borderline), 2 of which had chromosome 12 trisomy and the remaining case had balanced tetrasomy of chromosome 12. Chromosome 12 gain has been observed as a frequent CNA in the stroma of benign serous cystadenomas and cystadenofibromas, at lower rates in serous borderline ovarian tumors (27), and commonly in pure fibromas (43). HD of the *CDKN2A/2B* locus was observed in the adjacent epithelial DNA in all 3 cases, indicating that these tumors are molecularly very similar to the other tumors in the cohort despite the presence of co-existing stromal neoplasia.

Table 1. Genetic alterations in benign mucinous tumors

| Sample | 9p LOH | <i>CDKN2A</i> HD/mutations | <i>KRAS</i> | <i>BRAF</i> | <i>NRAS</i> | <i>TP53</i> | Other |
|------------------|----------|-------------------------------|------------------------|-------------|-------------|-------------|---|
| 8055 | CNLOH | HD | G12D | WT | — | WT | None |
| 907 ^b | LOH | HD | WT | WT | — | WT | LOH 1p22.1, 7q36.1, 16p12.1-21.3, 9q |
| 2408 | CNLOH | HD | WT | WT | WT | WT | None |
| IC512 | CNLOH | HD | WT | WT | WT | WT | LOH 9p23 |
| 11142 | LOH | WT | G12R | WT | — | WT | Gain 1q, 20 |
| 8676 | CNLOH | WT | G12V | WT | — | WT | None |
| IC446 | CNLOH | WT | G12V | WT | — | WT | None |
| IC94 | LOH | WT | G12V | WT | — | WT | None |
| 2845 | LOH | R58* | G12V/G12D ^a | WT | — | WT | None |
| IC214 | LOH | WT | WT | WT | — | WT | None |
| IC276 | LOH | A21-L32del | WT | WT | WT | V157F | Amp 11p15.2 (<i>RRAS2</i>), LOH 11p, 17p |
| IC294 | LOH | WT | WT | WT | WT | WT | Gain 1q, 6p, 8p11.23-p12, 9q, 11q13.1-q13.3, 11q13.4-11q14.1, q14.1, 12q13.3, LOH 6q, 8p12-pter, 11q12.1-q13.1, 11q13.3-q13.4, 11q14.1-qter, 17p, Xp22.33 |
| 2362 | WT | P75* | G12A | WT | — | WT | None |
| 3788 | WT | WT | G12D | WT | — | WT | None |
| 1249 | WT | WT | G12R | WT | — | R175H | LOH 14, 17p |
| 1735 | WT | WT | G12V | WT | — | WT | None |
| IC156 | WT | WT | G12V | WT | — | WT | None |
| 3045 | WT | WT | G13E | WT | — | WT | Gain 1q |
| IC335 | WT | WT | WT | WT | WT | WT | None |
| IC372 | WT | WT | WT | WT | WT | WT | None |
| <i>n</i> = 20 | 12 (60%) | 7 (35%) | 12 (60%) | 0 | 0 | 2 (10%) | 7 (35%) |

LOH, loss of heterozygosity = hemizygous deletion, CNLOH = copy neutral LOH. WT, wild-type.

^aLikely to be a result of 2 distinct tumor cell population with *KRAS*^{G12V/WT}, *KRAS*^{G12D/WT} cells, as previously described in mucinous ovarian tumors (67).

^bCo-occurring stromal copy number aberrations; gain chromosome 12.

Deleterious *CDKN2A* mutations

Mutation screening was done for exons 1 α -3 of *CDKN2A* and 4 truncating mutations and 2 frameshift mutations were identified (Tables 1 and 2); these mutations were confirmed as somatic by sequencing the matching germline DNA. These mutations were truncating only in the p16 ORF and not the ARF ORF, or targeted exon 1 α (p16-specific exon), suggesting p16 is the primary target. The majority of the mutations (5/6) occurred in cases with LOH of 9p21.3 and were thus homozygous.

Oncogene activation

Mutation screening was done using Sanger sequencing for the hotspot activating mutations of *KRAS*, known to be frequently mutated in MOTs. Mutation screening was also done for *BRAF*, *NRAS*, *HRAS*, *ERBB2* and *TP53* (Tables 1 and 2). Consistent with previous reports, *KRAS* was the most commonly mutated gene in both benign and borderline MOTs, with mutation rates of 60% and 64%, respectively (Tables 1 and 2). Low rates of *NRAS*, *BRAF* and *TP53* mutation were identified and no *ERBB2* mutations were

detected. A single case harbored a high level amplification of *RRAS2*, showing both an alternative oncogenic target and alternative mechanism of increasing activity. A high degree of overlap was noted between activating mutations and LOH of 9p; 50% of benign tumors with *KRAS* mutations also had 9p LOH, whereas 83% of borderline tumors with oncogenic mutations (*KRAS*, *BRAF*, or *NRAS*) also had 9p LOH (Table 3).

Immunohistochemistry analysis of p16, p53, phospho-ERK (p-ERK), CK7, and CK20

We carried out immunohistochemistry for p16, p53, p-ERK, CK7, and CK20 on a tissue microarray of 95 borderline tumors with scorable cores (Table S3) including 8 of the borderline tumors analyzed for somatic mutations described above. All 8 of these tumors were strongly positive for CK7 and negative or focally positive for CK20, supportive of their primary ovarian status. The only tumor that was *TP53* mutant stained strongly for p53. Three of 4 samples with a HD of *CDKN2A/2B* were negative for p16 and a fourth stained weakly in 1 out of the 4 cores on the TMA,

Table 2. Genetic alterations in borderline mucinous tumors

| Sample | 9p LOH | CDKN2A HD/mutation | KRAS | BRAF | NRAS | TP53 | Other |
|-------------------|----------|--------------------|----------|----------------------------|------|--------|--|
| 8566 | LOH | HD | G12C | WT | — | WT | None |
| IC263 | CNLOH | HD | G12C | WT | — | WT | Gain 7, Amp 9p21.1, CNLOH 12q,17q |
| IC387 | CNLOH | HD | G12C | WT | — | WT | None |
| IC537 | LOH | HD | G12C | WT | — | WT | Gain 9q |
| 5401 | LOH | HD | G12D | WT | — | WT | Gain 1q |
| IC289 | CNLOH | HD | G12D | WT | — | WT | None |
| 4584 | CNLOH | HD | G12V | WT | — | WT | None |
| 6181 | LOH | HD | G12V | WT | — | R273C | Gain 1q21.3-q23.1, 2q33.2-qter, 6q22.1-qter, 17q, 19p13.2, LOH 6p21.1-pter, 9, 17p, 19p12-p13.11, 19p13.12-pter, X |
| 4779 ^b | LOH | HD | G12V | WT | — | WT | None |
| IC531 | CNLOH | HD | G12V | WT | — | WT | Gain 3, 7, 5p13.1-q11.2 |
| 2895 ^b | CNLOH | HD | WT | V600E + indel ^a | — | WT | None |
| IC92 | CNLOH | HD | WT | WT | WT | WT | Gain 7p22.1-p11.2, LOH 5q11.2, 8p11.22, 20p13, CNLOH 1q |
| 4691 | CNLOH | R80* | G12D | WT | — | WT | None |
| 4515 | CNLOH | WT | G12D | WT | — | WT | Amp 17q21.3, LOH 9p23, 21, CNLOH 17q12-qter |
| 4551 | CNLOH | WT | WT | V600E | — | WT | None |
| 4884 | LOH | K62fsV | WT | WT | Q61R | WT | LOH 9q33.2-9q34.12, 21 |
| IC388 | LOH | R58* | WT | WT | WT | WT | Gain 1q, 2, 3, 6, 7p, 10, 12p, 15, 16, 17q, 18, 19q, 20, 22 LOH 5, 7q, 9, 14, 17p, 19p, 21 |
| 528 | WT | WT | G12C | WT | — | WT | None |
| 2063 | WT | WT | G12D | WT | — | WT | None |
| IC186 | WT | WT | WT | V600E | — | WT | Gain 7, LOH 18p11.23 |
| 11552 | WT | WT | WT | WT | WT | WT | None |
| IC322 | WT | WT | WT | WT | WT | WT | None |
| <i>n</i> = 22 | 17 (77%) | 15 (68%) | 14 (64%) | 3 (14%) | 1 | 1 (5%) | 10 (45%) |

LOH, loss of heterozygosity = hemizygous deletion, CNLOH = copy neutral LOH. (Note: Large LOH events with co-existing focal HD was frequently observed). WT, wildtype. ^a*BRAF* c.1799G>A, 1800_1803inv, 1804-1815del; predicted to be activating based on similarity to previously reported mutation (68). ^bCo-occurring stromal copy number aberrations; gain chromosome 12.

possibly representative of tumor heterogeneity. One sample with LOH of 9p stained weakly for p16. Of the samples without LOH at *CDKN2A/2B* 1 core stained positive for p16 and the other stained negative. All 8 borderline cases had *KRAS* mutations, however, only 4 of 8 cases were scored strongly positive for p-ERK (1 case was strongly positive in 2/4 cores), indicative of activation of the RAS/MEK/ERK pathway.

Overall, across the 95 borderline tumors on the TMA, the rate of p16 negative tumors was 65%, similar to the rates of p16 HD (55%) and p16 LOH (77%) observed in the copy number data. The rate of positive p-ERK staining across the 95 borderline cases on the TMA was 59% and was notably lower than the rates of RAS/RAF activating mutation (82%) in the 22 borderline cases screened by Sanger sequencing. P-ERK staining was found to be predominantly focal, with some heterogeneity between cores from the same tumor.

Staining rates for p53, CK7, and CK20 were similar for the 8 BL cases as for the entire 95 tumors included in the TMA (Supplementary Table S3).

Across the entire set of 95 borderline tumors, an inverse relationship between p16 status and p-ERK status was identified, with over half (53%) of the borderline tumors displaying negative or very weak p16 staining and strong p-ERK staining (Table 4). Fifteen cases (17%) displayed the reverse, with strong p16 staining and negative or very weak p-ERK staining. A small number of cases displayed strong staining for both p16 and p-ERK, whereas 24% of cases were negative for both.

Discussion

Genetic alterations of MOTs

Activating *KRAS* mutations are recognized as one of the dominant features of MOTs but we have showed that other

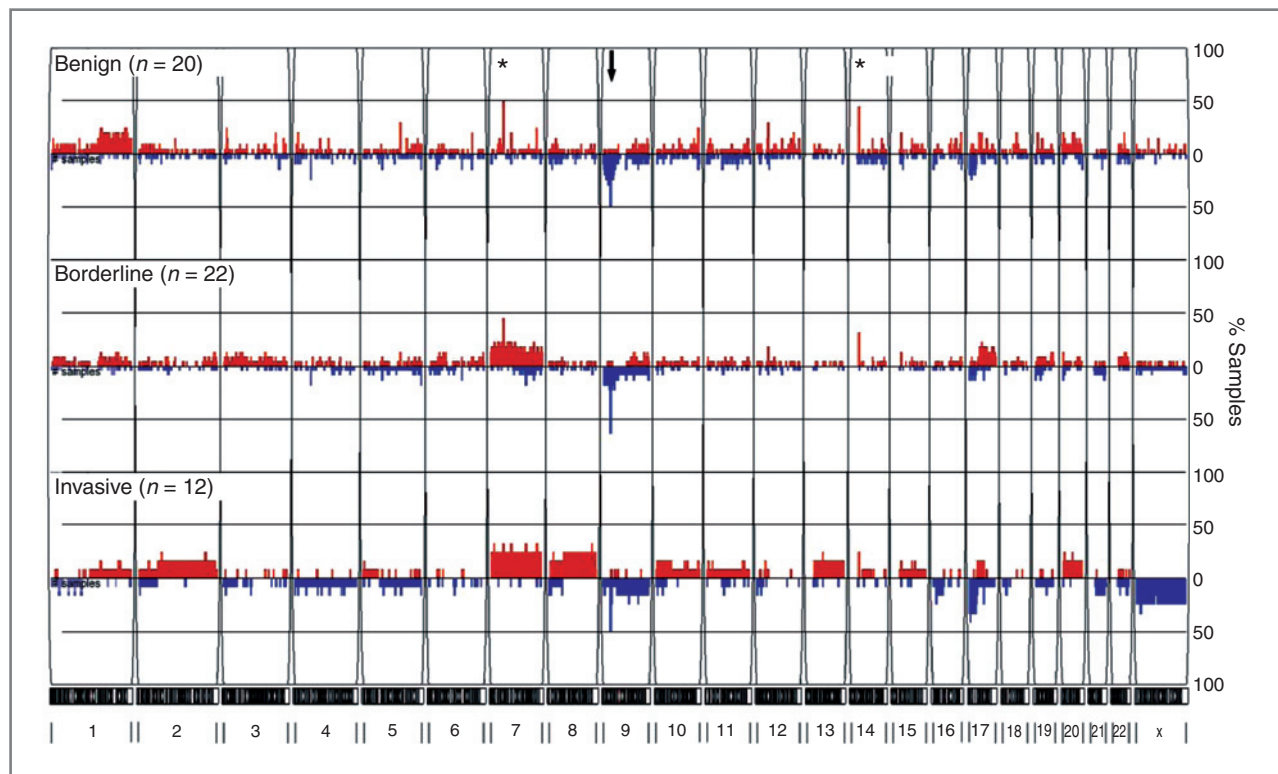

Figure 1. Frequency plot of CNA in mucinous tumors. Benign ($n = 20$), borderline ($n = 22$), and invasive ($n = 12$)⁴⁰ mucinous ovarian tumors, from chromosome 1 at left to chromosome X at right. Gains are above the line (red) and losses below (blue), with percentage of samples scaled to 100%. Arrowhead locates recurrent deletions focused at 9p21.3 (*CDKN2A/2B*). Asterisks indicate recurrently identified amplifications located at T-cell receptor gene clusters at 7p14 and 14q11.2, which are artifacts that arise from normalizing against lymphocyte DNA.

members of the RAS family and pathways are also activated in these tumors. We identified mutations in *BRAF* and *NRAS*, whereas an alternative mechanism via high-level amplification was identified for *RRAS2*. As previously reported, all oncogenic events within the RAS/RAF pathway were mutually exclusive (44–46). Over 80% of the borderline mucinous tumors had an oncogenic event, although this was not an exhaustive investigation and additional mechanisms of RAS/RAF pathway activation may occur in these tumors. Our study has also established a clear continuity of the alterations observed in benign and borderline MOTs consistent with the former being a precursor to the latter. Perhaps surprisingly, benign MOTs harbor a similar frequency of certain alterations to the borderline tumors, including numerous copy number, LOH changes and *KRAS* and *TP53* somatic mutations indicating that many benign MOTs are poised for progression.

LOH or HD targeting 9p and 9p21.3 are early events in MOTs, occurring in 60% of benign tumors. Interestingly, the proportion of HD events relative to LOH events is significantly higher in borderline tumors (0.71) compared with benign tumors (0.33), suggesting that silencing all 3 protein products (p16^{INK4A}, ARF, and p15^{INK4B}) in this region offers a significant selective advantage. These 3 proteins have functions central to cell cycle regulation, cellular senescence, p53 regulation and apoptosis. This is consistent with the observation that elimination of the

entirety of *CDKN2A* (p16^{INK4A} and ARF) is more oncogenic in mouse models compared with loss of either p16^{INK4A} or ARF functions alone (47), whereas loss of both *CDKN2A* and *CDKN2B* is more oncogenic in mouse models than loss of *CDKN2A* (p16^{INK4A} and ARF) alone (48).

It is unclear from these data whether oncogene activation or *CDKN2A/2B* deficiency occurs first, as we observed similar numbers of benign tumors with either RAS pathway activation or p16 deficiency. In other tumor types, p16^{INK4A} expression has been reported to increase from benign to invasive neoplasms in an attempt to downregulate an upregulated cell-cycle program, suggesting selection for p16^{INK4A} inactivation may occur subsequent to oncogene activation to allow escape from oncogene-induced senescence (49–51). However, it was notable that the co-occurrence of RAS activation and homozygous *CDKN2A* inactivation was higher in the borderline tumors ($P = 0.06$, Fisher's exact test) with only 3 of 20 benign tumors harboring both aberrations compared with 13 of 22 borderline tumors ($P = 0.005$, Fisher's exact test). Interestingly, in our previous study of serous benign and borderline tumors (27), deletion of *CDKN2A/2B* was not observed, despite a high incidence of RAS pathway activation in serous borderline tumors (~60%).

Mouse modelling of co-existing *KRAS*^{G12D} mutations with loss of p16^{INK4A} activity in the mouse pancreas has shown that this combination results in aggressive

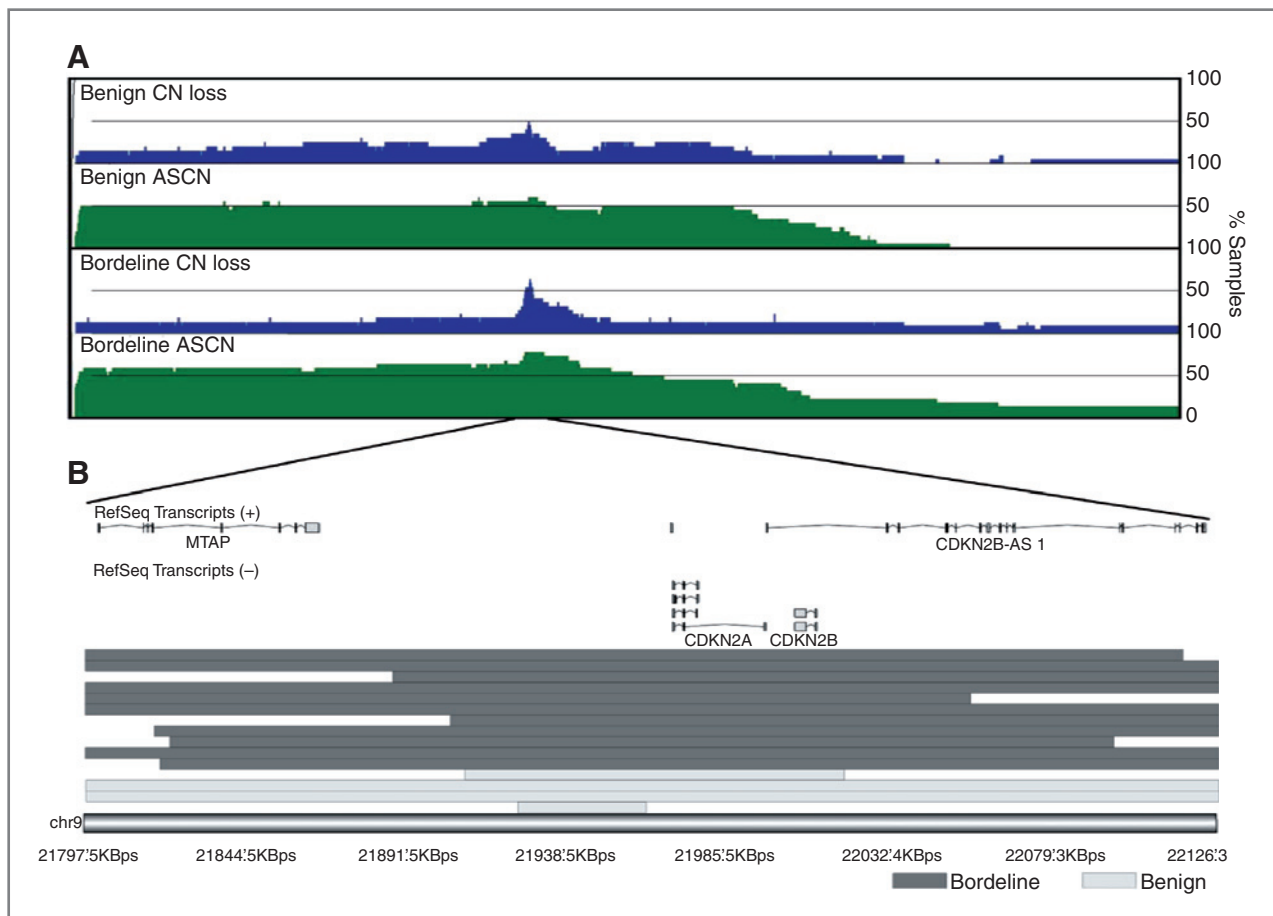

Figure 2. CN LOH and HDs at *CDKN2A* are frequently observed in mucinous ovarian precursors. A, frequency plot comparing copy number (CN) loss and LOH (allele-specific copy number loss, (ASCN), including copy neutral LOH as well as HD) in benign (top) and borderline (bottom) tumors. B, zoomed view of HDs at 9p21.3 in benign and borderline tumors.

metastatic neoplasms, compared with no neoplasms or localized neoplasms with individual mutations alone (52). Intriguingly, although in the current study the vast majority of borderline MOTs carry both an oncogenic mutation and inactivated *CDKN2A/2B*, the low incidence

of MOCs must make tumor progression even in this context quite infrequent. In the ovarian context, additional genetic or epigenetic events may be required for invasiveness. Our previous study of invasive MOC identified additional copy number changes on several chromosomes, including 7 gain,

Table 3. Immunohistochemistry of selected borderline samples

| Sample | p16 (IHC/CN) | p-ERK (IHC/RAS) | p53 (IHC/MUT) | CK7 | CK20 |
|--------|----------------|--------------------|---------------|-----|------|
| 4691 | -/LOH | +++/ <i>KRAS</i> | -/N | +++ | + |
| 4584 | -/HD | -/ <i>KRAS</i> | -/N | +++ | - |
| 5401 | -/HD | +++/ <i>KRAS</i> | -/N | +++ | + |
| 6181 | -/HD | +++/ <i>KRAS</i> | +++/ <i>Y</i> | +++ | - |
| 4515 | +/ <i>LOH</i> | -/ <i>KRAS</i> | -/N | +++ | + |
| 2063 | -/ <i>WT</i> | -/ <i>KRAS</i> | -/N | +++ | + |
| 528 | +++/ <i>WT</i> | Mixed/ <i>KRAS</i> | -/N | +++ | + |
| 4779 | -/HD | -/ <i>KRAS</i> | -/N | +++ | + |

IHC, immunohistochemistry result; -, negative, + weakly or focally positive, +++ strongly or diffusely positive; HD at *CDKN2A/2B*; *WT*, no CN or LOH at *CDKN2A/2B*; *LOH*, CN loss or CNN LOH at *CDKN2A/2B*; *MUT*, mutation of p53, N, no mutation, Y, p53 mutation positive; *KRAS*, *KRAS* mutation.

Table 4. Staining patterns for p16 and p-ERK

| | p16-/p-ERK+ | p16+/p-ERK- | p16+/p-ERK+ | p16-/p-ERK- | Fisher's exact test |
|----------------------------|-------------|-------------|-------------|-------------|---------------------|
| No. cases (<i>N</i> = 95) | 48 | 15 | 5 | 22 | <i>P</i> = 0.0007 |
| % cases | 53% | 17% | 5.60% | 24% | |

NOTE: Five cases had either inverse staining patterns within the cores (*n* = 3) or ambiguous staining patterns (*n* = 2). BL, borderline; CK, cytokeratin; CN, copy number; CNA, copy number aberrations; CN LOH, copy neutral LOH; EOC, epithelial ovarian carcinoma; HGSC, high grade serous carcinoma; IHC, immunohistochemistry; LOH, loss of heterozygosity; MOC, mucinous ovarian carcinoma; MOT, mucinous ovarian tumor; TMA, tissue microarray.

8q gain, 17p LOH, and 17q gain, however, none of these were observed at a high frequency in this small cohort.

Activation of ERK1/2 (p-ERK) has been showed in cultures of transformed cells to be induced downstream of activated RAS and RAF, and is used as a functional readout for RAS/RAF/MEK/ERK pathway activation (53, 54). In this study, however, only 50% of tumors with activating *KRAS* mutations were found to have activated ERK1/2 by immunohistochemistry. This is consistent with studies in melanoma that found activating *BRAF* and *NRAS* mutations to have no correlation with p-ERK status (55). This study also identified a clear inverse relationship between p-ERK and p16 staining (*P* = 0.0007, Fisher's Exact Test; Table 4) and a high level of overlap between activating *KRAS* mutations and p16 loss. Both the lack of correlation between *KRAS* mutation status and ERK phosphorylation, and the inverse relationship between p-ERK and p16 status can be explained by the negative regulation of *KRAS* expression and activity by p16 (56). When p16 is actively expressed *KRAS* activity is downregulated and ERK is not phosphorylated, therefore p-ERK status is dependent on and correlates with p16 status, even in the presence of an activating *KRAS* mutation. These data reiterate in ovarian tissues the findings of Rabien and colleagues (56) in pancreatic and colon cancer cells.

Mutations in the tumor suppressor *TP53* were observed at low rates in borderline and perhaps surprisingly, in benign mucinous tumors. These mutations occurred in the context of *KRAS* mutation (*n* = 1), p16 inactivation (*n* = 1), or both (*n* = 1). In mouse models, addition of *TP53* mutation has been showed to increase tumorigenicity of cells above that of either activated *KRAS* or inactivated p16 alone (57). *TP53* mutations have been reported in 20% of invasive MOC (*n* = 5; ref. 58) but there is currently insufficient data to draw definitive conclusions as to whether *TP53* mutation distinguishes high and low grade mucinous tumors as clearly showed for serous ovarian carcinomas.

Amplification of *ERBB2* has been previously reported as relatively common in MOCs and has also been observed in mucinous borderline tumors (59, 60). No focal 17q amplification of *ERBB2* was observed in any of the samples in this study. A single borderline tumor was found to carry an extra copy of the entire arm of 17q, where *ERBB2* is located. Although previous reports have showed that polysomy-17 does not correlate with Her2 expression, polysomy-17

occurs more frequently in samples with *ERBB2* amplification and may be a precursor aberration (61, 62). No samples were found to have *ERBB2* mutations although we only focused on exon 20, which has been previously reported as an *ERBB2* mutation hotspot in serous borderline ovarian tumors (63).

Cell of origin for MOTs

Extra-ovarian mucinous carcinomas have a long history of misdiagnosis as primary ovarian tumors after metastasizing to the ovary in a form highly similar to primary MOCs. These metastases may arise from a wide variety of primary sites, including the pancreas, colon, appendix, breast and lung (64, 65). In a reassessment of archival MOC cases, the majority (80%) of MOCs were reclassified as extra-ovarian in origin with only 2.4% to 4.9% retaining the classification of primary ovarian epithelial carcinoma (21, 64). Diagnosis of metastases is confounded by the tendency of some mucinous metastases to form large, cystic masses with extensive apparent benign and borderline elements known as a "maturation" phenomenon (66). In recent decades guidelines have been established to aid the diagnosis of primary and secondary carcinomas, such as size, morphology, laterality and tissue-specific immunohistochemistry (39). The majority of tumors are able to be distinguished using these features, however, these are broad guidelines and some tumors remain difficult to classify. In the cohort analyzed here, each case was reviewed using these criteria to exclude cases arising from an extra-ovarian origin. The genetic similarities between the tumors in this study and the invasive MOC studied previously (*n* = 12) suggest that MOC are likely to develop through a classic adenoma-borderline-carcinoma sequence within the ovary, however, a closely related pathway at an extra-ovarian site cannot be entirely excluded. None of the cases in this study had teratomatous elements reported. More MOC and extra-ovarian mucinous carcinomas need to be analyzed to evaluate these possibilities.

Conclusions

This study is the largest and highest resolution analysis of mucinous benign and borderline tumors conducted to date and provides strong support for these precursors being the origin of primary ovarian mucinous adenocarcinomas. Although a number of nonovarian potential precursors

have been postulated, no *bona fide* alternative precursor has been identified for the majority of benign or borderline MOTs, and mucinous tumors may remain as the only true primary ovarian tumors. Current data does not, however, preclude the possibility that benign mucinous epithelial cells undergo migration from an unknown primary location to the ovary, which may provide an ideal niche for growth and tumorigenesis. The high level of uniformity in the molecular events underlying the pathogenesis of MOTs provides an opportunity for treatments targeting specific mutations and pathways. Further molecular characterization is required to determine whether molecular events can be identified that can distinguish between mucinous tumors of ovarian and extra-ovarian origin.

Disclosure of Potential Conflicts of Interest

No potential conflicts of interest were disclosed.

Authors' Contributions

Conception and design: S.M. Hunter, K.L. Gorringer, I.G. Campbell

Development of methodology: M. Christie, I.G. Campbell

Acquisition of data (provided animals, acquired and managed patients, provided facilities, etc.): S.M. Hunter, D.D. Bowtell, I.G. Campbell

References

- DePriest PD, Banks ER, Powell DE, van Nagell JR Jr, Gallion HH, Puls LE, et al. Endometrioid carcinoma of the ovary and endometriosis: the association in postmenopausal women. *Gynecol Oncol* 1992;47:71–5.
- Vercellini P, Parazzini F, Bolis G, Carinelli S, Dindelli M, Vendola N, et al. Endometriosis and ovarian cancer. *Am J Obstet Gynecol* 1993;169:181–2.
- Chew S, Tham KF, Ratnam SS. A series of ovarian clear cell and endometrioid carcinoma and their association with endometriosis. *Singapore Med J* 1997;38:289–91.
- Jiang X, Morland SJ, Hitchcock A, Thomas EJ, Campbell IG. Allelotyping of endometriosis with adjacent ovarian carcinoma reveals evidence of a common lineage. *Cancer Res* 1998;58:1707–12.
- Crum CP, Drapkin R, Miron A, Ince TA, Muto M, Kindelberger DW, et al. The distal fallopian tube: a new model for pelvic serous carcinogenesis. *Curr Opin Obstet Gynecol* 2007;19:3–9.
- Kindelberger DW, Lee Y, Miron A, Hirsch MS, Feltmate C, Medeiros F, et al. Intraepithelial carcinoma of the fimbria and pelvic serous carcinoma: Evidence for a causal relationship. *Am J Surg Pathol* 2007;31:161–9.
- Carlson J, Roh MH, Chang MC, Crum CP. Recent advances in the understanding of the pathogenesis of serous carcinoma: the concept of low- and high-grade disease and the role of the fallopian tube. *Diagn Histopathol (Oxf)* 2008;14:352–65.
- Tone AA, Begley H, Sharma M, Murphy J, Rosen B, Brown TJ, et al. Gene expression profiles of luteal phase fallopian tube epithelium from BRCA mutation carriers resemble high-grade serous carcinoma. *Clin Cancer Res* 2008;14:4067–78.
- Roelofsens T, van Kempen LC, van der Laak JA, van Ham MA, Bulten J, Massuger LF. Concurrent endometrial intraepithelial carcinoma (EIC) and serous ovarian cancer: can EIC be seen as the precursor lesion? *Int J Gynecol Cancer*. 2012;22(3):457–64.
- Laury AR, Ning G, Quick CM, Bijron J, Parast MM, Betensky RA, et al. Fallopian tube correlates of ovarian serous borderline tumors. *Am J Surg Pathol* 2011;35:1759–65.
- Kurman RJ, Vang R, Junge J, Hannibal CG, Kjaer SK, Shih Ie M. Papillary tubal hyperplasia: the putative precursor of ovarian atypical proliferative (borderline) serous tumors, noninvasive implants, and endosalpingiosis. *Am J Surg Pathol* 2011;35:1605–14.
- Li J, Abushahin N, Pang S, Xiang L, Chambers SK, Fadare O, et al. Tubal origin of 'ovarian' low-grade serous carcinoma. *Mod Pathol* 2011;24:1488–99.
- Yang HP, Trabert B, Murphy MA, Sherman ME, Sampson JN, Brinton LA, et al. Ovarian cancer risk factors by histologic subtypes in the NIH-AARP diet and health study. *Int J Cancer*. 2012;131(4):938–48.
- Gates MA, Rosner BA, Hecht JL, Tworoger SS. Risk factors for epithelial ovarian cancer by histologic subtype. *Am J Epidemiol* 2010;171:45–53.
- Soegaard M, Jensen A, Hogdall E, Christensen L, Hogdall C, Blaaup J, et al. Different risk factor profiles for mucinous and nonmucinous ovarian cancer: results from the Danish MALOVA study. *Cancer Epidemiol Biomarkers Prev* 2007;16:1160–6.
- Seidman JD, Khedmati F. Exploring the histogenesis of ovarian mucinous and transitional cell (Brenner) neoplasms and their relationship with Walthard cell nests: a study of 120 tumors. *Arch Pathol Lab Med* 2008;132:1753–60.
- Wong AK, Seidman JD, Barbuto DA, McPhaul LW, Silva EG. Mucinous metaplasia of the fallopian tube: a diagnostic pitfall mimicking metastasis. *Int J Gynecol Pathol* 2011;30:36–40.
- Barakat RR, Markman M, Randall ME, editors. *Principles and practice of gynecologic oncology*. Philadelphia, PA: Lippincott Williams & Wilkins; 2009.
- Bamias A, Psaltopoulou T, Sotiropoulou M, Haidopoulos D, Lianos E, Bournakis E, et al. Mucinous but not clear cell histology is associated with inferior survival in patients with advanced stage ovarian carcinoma treated with platinum-paclitaxel chemotherapy. *Cancer* 2010;116:1462–8.
- Bamias A, Sotiropoulou M, Zagouri F, Trachana P, Sakellariou K, Kostouros E, et al. Prognostic evaluation of tumor type and other histopathological characteristics in advanced epithelial ovarian cancer, treated with surgery and paclitaxel/carboplatin chemotherapy: Cell type is the most useful prognostic factor. *Eur J Cancer*. 2012;48(10):1476–83.
- Shimada M, Kigawa J, Ohishi Y, Yasuda M, Suzuki M, Hiura M, et al. Clinicopathological characteristics of mucinous adenocarcinoma of the ovary. *Gynecol Oncol* 2009;113:331–4.
- Hess V, A'Hern R, Nasiri N, King DM, Blake PR, Barton DP, et al. Mucinous epithelial ovarian cancer: a separate entity requiring specific treatment. *J Clin Oncol* 2004;22:1040–4.
- Shyr YM, Su CH, Tsay SH, Lui WY. Mucin-producing neoplasms of the pancreas. Intraductal papillary and mucinous cystic neoplasms. *Ann Surg* 1996;223:141–6.

Analysis and interpretation of data (e.g., statistical analysis, biostatistics, computational analysis): S.M. Hunter, K.L. Gorringer, M. Christie, I. G. Campbell

Writing, review, and/or revision of the manuscript: S.M. Hunter, K.L. Gorringer, M. Christie, D.D. Bowtell, I.G. Campbell

Administrative, technical, or material support (i.e., reporting or organizing data, constructing databases): S.M. Rowley, I.G. Campbell

Study supervision: I.G. Campbell

Acknowledgments

We would like to thank Kelly Waldeck for her expertise and assistance in performing the phospho-ERK IHC staining.

Grant Support

This study was supported by the Victorian Breast Cancer Research Consortium (VBCRC) and the National Health & Medical Research Council of Australia (NHMRC, ID 628630) and the Emer Casey Foundation. The AOCS was supported by the U.S. Army Medical Research and Materiel Command under DAMD17-01-1-0729, The Cancer Council Tasmania and The Cancer Foundation of Western Australia and the National Health and Medical Research Council of Australia (NHMRC; ID400413).

The costs of publication of this article were defrayed in part by the payment of page charges. This article must therefore be hereby marked *advertisement* in accordance with 18 U.S.C. Section 1734 solely to indicate this fact.

Received April 3, 2012; revised July 4, 2012; accepted August 5, 2012; published OnlineFirst August 13, 2012.

24. Akwari OE, Tucker A, Seigler HF, Itani KM. Hepatobiliary cystadenoma with mesenchymal stroma. *Ann Surg* 1990;211:18-27.
25. Devaney K, Goodman ZD, Ishak KG. Hepatobiliary cystadenoma and cystadenocarcinoma. A light microscopic and immunohistochemical study of 70 patients. *Am J Surg Pathol* 1994;18:1078-91.
26. Tenti P, Romagnoli S, Pellegata NS, Zappatore R, Giunta P, Ranzani GN, et al. Primary retroperitoneal mucinous cystoadenocarcinomas: an immunohistochemical and molecular study. *Virchows Arch* 1994;424:53-7.
27. Hunter SM, Anglesio MS, Sharma R, Gilks CB, Melnyk N, Chiew YE, et al. Copy Number Aberrations in Benign Serous Ovarian Tumors: A Case for Reclassification? *Clin Cancer Res* 2011;17:7273-82.
28. Sieben NL, Macropoulos P, Roemen GM, Kolkman-Uljee SM, Jan Fleuren G, Houmadi R, et al. In ovarian neoplasms, BRAF, but not KRAS, mutations are restricted to low-grade serous tumors. *J Pathol* 2004;202:336-40.
29. Thomas NA, Neville PJ, Baxter SW, Campbell IG. Genetic analysis of benign ovarian tumors. *Int J Cancer* 2003;105:499-505.
30. Mayr D, Hirschmann A, Lohrs U, Diebold J. KRAS and BRAF mutations in ovarian tumors: a comprehensive study of invasive carcinomas, borderline tumors and extraovarian implants. *Gynecol Oncol* 2006;103:883-7.
31. Cuatrecasas M, Villanueva A, Matias-Guiu X, Prat J. K-ras mutations in mucinous ovarian tumors: a clinicopathologic and molecular study of 95 cases. *Cancer* 1997;79:1581-6.
32. Suzuki M, Saito S, Saga Y, Ohwada M, Sato I. Mutation of K-RAS protooncogene and loss of heterozygosity on 6q27 in serous and mucinous ovarian carcinomas. *Cancer Genet Cytogenet* 2000;118:132-5.
33. Mok SC, Bell DA, Knapp RC, Fishbaugh PM, Welch WR, Muto MG, et al. Mutation of K-ras protooncogene in human ovarian epithelial tumors of borderline malignancy. *Cancer Res* 1993;53:1489-92.
34. Puls LE, Powell DE, DePriest PD, Gallion HH, Hunter JE, Kryscio RJ, et al. Transition from benign to malignant epithelium in mucinous and serous ovarian cystadenocarcinoma. *Gynecol Oncol* 1992;47:53-7.
35. Lee KR, Scully RE. Mucinous tumors of the ovary: a clinicopathologic study of 196 borderline tumors (of intestinal type) and carcinomas, including an evaluation of 11 cases with 'pseudomyxoma peritonei'. *Am J Surg Pathol* 2000;24:1447-64.
36. Riopel MA, Ronnett BM, Kurman RJ. Evaluation of diagnostic criteria and behavior of ovarian intestinal-type mucinous tumors: atypical proliferative (borderline) tumors and intraepithelial, microinvasive, invasive, and metastatic carcinomas. *Am J Surg Pathol* 1999;23:617-35.
37. Bryan EJ, Watson RH, Davis M, Hitchcock A, Foulkes WD, Campbell IG. Localization of an ovarian cancer tumor suppressor gene to a 0.5-cM region between D22S284 and CYP2D, on chromosome 22q. *Cancer Res* 1996;56:719-21.
38. Merritt MA, Green AC, Nagle CM, Webb PM. Talcum powder, chronic pelvic inflammation and NSAIDs in relation to risk of epithelial ovarian cancer. *Int J Cancer* 2008;122:170-6.
39. Lee KR, Young RH. The distinction between primary and metastatic mucinous carcinomas of the ovary: gross and histologic findings in 50 cases. *Am J Surg Pathol* 2003;27:281-92.
40. Goringe KL, Campbell IG. Large-scale genomic analysis of ovarian carcinomas. *Mol Oncol* 2009;3:157-64.
41. Ramakrishna M, Williams LH, Boyle SE, Bearfoot JL, Sridhar A, Speed TP, et al. Identification of candidate growth promoting genes in ovarian cancer through integrated copy number and expression analysis. *PLoS One* 2010;5:e9983.
42. Goringe KL, Ramakrishna M, Williams LH, Sridhar A, Boyle SE, Bearfoot JL, et al. Are there any more ovarian tumor suppressor genes? A new perspective using ultra high-resolution copy number and loss of heterozygosity analysis. *Genes Chromosomes Cancer* 2009;48:931-42.
43. Persons DL, Hartmann LC, Herath JF, Keeney GL, Jenkins RB. Fluorescence in situ hybridization analysis of trisomy 12 in ovarian tumors. *Am J Clin Pathol* 1994;102:775-9.
44. Benvenuti S, Sartore-Bianchi A, Di Nicolantonio F, Zanon C, Moroni M, Veronese S, et al. Oncogenic activation of the RAS/RAF signaling pathway impairs the response of metastatic colorectal cancers to anti-epidermal growth factor receptor antibody therapies. *Cancer Res* 2007;67:2643-8.
45. Brose MS, Volpe P, Feldman M, Kumar M, Rishi I, Gerrero R, et al. BRAF and RAS mutations in human lung cancer and melanoma. *Cancer Res* 2002;62:6997-7000.
46. Davies H, Bignell GR, Cox C, Stephens P, Edkins S, Clegg S, et al. Mutations of the BRAF gene in human cancer. *Nature* 2002;417:949-54.
47. Sharpless NE, Ramsey MR, Balasubramanian P, Castrillon DH, DePinho RA. The differential impact of p16(INK4a) or p19(ARF) deficiency on cell growth and tumorigenesis. *Oncogene* 2004;23:379-85.
48. Krimpenfort P, Ijpenberg A, Song JY, van der Valk M, Nawijn M, Zevenhoven J, et al. p15Ink4b is a critical tumor suppressor in the absence of p16Ink4a. *Nature* 2007;448:943-6.
49. Zhang Z, Rosen DG, Yao JL, Huang J, Liu J. Expression of p14ARF, p15INK4b, p16INK4a, and DCR2 increases during prostate cancer progression. *Mod Pathol* 2006;19:1339-43.
50. Collado M, Gil J, Efeyan A, Guerra C, Schuhmacher AJ, Barradas M, et al. Tumor biology: senescence in premalignant tumors. *Nature* 2005;436:642.
51. Dai CY, Furth EE, Mick R, Koh J, Takayama T, Niitsu Y, et al. p16(INK4a) expression begins early in human colon neoplasia and correlates inversely with markers of cell proliferation. *Gastroenterology* 2000;119:929-42.
52. Aguirre AJ, Bardeesy N, Sinha M, Lopez L, Tuveson DA, Horner J, et al. Activated Kras and Ink4a/Arf deficiency cooperate to produce metastatic pancreatic ductal adenocarcinoma. *Genes Dev* 2003;17:3112-26.
53. Ikenoue T, Hikiba Y, Kanai F, Aragaki J, Tanaka Y, Imamura J, et al. Different effects of point mutations within the B-Raf glycine-rich loop in colorectal tumors on mitogen-activated protein/extracellular signal-regulated kinase kinase/extracellular signal-regulated kinase and nuclear factor kappaB pathway and cellular transformation. *Cancer Res* 2004;64:3428-35.
54. Wan PT, Garnett MJ, Roe SM, Lee S, Niculescu-Duvaz D, Good VM, et al. Mechanism of activation of the RAF-ERK signaling pathway by oncogenic mutations of B-RAF. *Cell* 2004;116:855-67.
55. Houben R, Vetter-Kauczok CS, Ortmann S, Rapp UR, Broecker EB, Becker JC. Phospho-ERK staining is a poor indicator of the mutational status of BRAF and NRAS in human melanoma. *J Invest Dermatol* 2008;128:2003-12.
56. Rabien A, Sanchez-Ruderisch H, Schulz P, Otto N, Wimmel A, Wiedenmann B, et al. Tumor suppressor p16(INK4a) controls oncogenic K-Ras function in human pancreatic cancer cells. *Cancer Sci* 2012;103(2):169-75.
57. Sharpless NE, Alson S, Chan S, Silver DP, Castrillon DH, DePinho RA. p16(INK4a) and p53 deficiency cooperate in tumorigenesis. *Cancer Res* 2002;62:2761-5.
58. Leitao MM, Soslow RA, Baergen RN, Olvera N, Arroyo C, Boyd J. Mutation and expression of the TP53 gene in early stage epithelial ovarian carcinoma. *Gynecol Oncol* 2004;93:301-6.
59. McAlpine JN, Wiegand KC, Vang R, Ronnett BM, Adamiak A, Kobel M, et al. HER2 overexpression and amplification is present in a subset of ovarian mucinous carcinomas and can be targeted with trastuzumab therapy. *BMC Cancer* 2009;9:433.
60. Lin WL, Kuo WH, Chen FL, Lee MY, Ruan A, Tyan YS, et al. Identification of the coexisting HER2 gene amplification and novel mutations in the HER2 protein-overexpressed mucinous epithelial ovarian cancer. *Ann Surg Oncol* 2011;18:2388-94.
61. Lin CK, Lin WL, Chen FL, Lee MY, Kuo JF, Ruan A, et al. Assessing the impact of polysomy-17 on HER2 status and the correlations of HER2 status with prognostic variables (ER, PR, p53, Ki-67) in epithelial ovarian cancer: a tissue microarray study using immunohistochemistry and fluorescent in situ hybridization. *Int J Gynecol Pathol* 2011;30:372-9.
62. Zhu X, Lu Y, Lu H, Yang W, Tu X, Cai X, et al. Genetic alterations and protein expression of HER2 and chromosome 17 polysomy in breast cancer. *Hum Pathol* 2011;42:1499-504.
63. Anglesio MS, Arnold JM, George J, Tinker AV, Tothill R, Waddell N, et al. Mutation of ERBB2 provides a novel alternative

- mechanism for the ubiquitous activation of RAS-MAPK in ovarian serous low malignant potential tumors. *Mol Cancer Res* 2008;6:1678–90.
64. Seidman JD, Kurman RJ, Ronnett BM. Primary and metastatic mucinous adenocarcinomas in the ovaries: incidence in routine practice with a new approach to improve intraoperative diagnosis. *Am J Surg Pathol* 2003;27:985–93.
65. Young RH, Hart WR. Metastases from carcinomas of the pancreas simulating primary mucinous tumors of the ovary. A report of seven cases. *Am J Surg Pathol* 1989;13:748–56.
66. Young RH. From krukensberg to today: the ever present problems posed by metastatic tumors in the ovary: part I. Historical perspective, general principles, mucinous tumors including the krukensberg tumor. *Adv Anat Pathol* 2006;13:205–27.
67. Garrett AP, Lee KR, Colitti CR, Muto MG, Berkowitz RS, Mok SC. k-ras mutation may be an early event in mucinous ovarian tumorigenesis. *Int J Gynecol Pathol* 2001;20:244–51.
68. Barzon L, Masi G, Boschin IM, Lavezzo E, Pacenti M, Casal Ide E, et al. Characterization of a novel complex BRAF mutation in a follicular variant papillary thyroid carcinoma. *Eur J Endocrinol* 2008;159:77–80.

Clinical Cancer Research

Pre-Invasive Ovarian Mucinous Tumors Are Characterized by *CDKN2A* and *RAS* Pathway Aberrations

Sally M. Hunter, Kylie L. Goringe, Michael Christie, et al.

Clin Cancer Res Published OnlineFirst August 13, 2012.

Updated version Access the most recent version of this article at:
doi:[10.1158/1078-0432.CCR-12-1103](https://doi.org/10.1158/1078-0432.CCR-12-1103)

Supplementary Material Access the most recent supplemental material at:
<http://clincancerres.aacrjournals.org/content/suppl/2012/08/13/1078-0432.CCR-12-1103.DC1>

E-mail alerts [Sign up to receive free email-alerts](#) related to this article or journal.

Reprints and Subscriptions To order reprints of this article or to subscribe to the journal, contact the AACR Publications Department at pubs@aacr.org.

Permissions To request permission to re-use all or part of this article, use this link
<http://clincancerres.aacrjournals.org/content/early/2012/09/16/1078-0432.CCR-12-1103>.
Click on "Request Permissions" which will take you to the Copyright Clearance Center's (CCC) Rightslink site.